



SAW THE WAY FOUNDATION.

PATIENT REGISTRATIN FORM FOR MEDICAL ASSISTANCE.

DATE:14-09-2024.

PATIENT DETAILS:

PATIENT'S NAME :AKASH

AGE: 01 yr

GENDER : MALE

FATHER'S NAME: Mr. CHHANGUR PRASAD

OCCUPATION: LABOUR

SIBLING :5 SISTERS

FAMILY INCOME: NA

PATIENT SUFFERING FROM :LUNGS CANCER (PNET)

TREATMENTIS DONE AT :Aiims Hospital, New Delhi



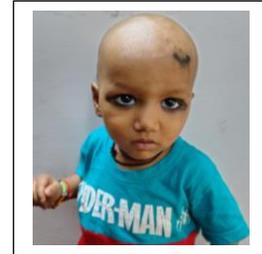

PATIENT SUMMARY:

Akash is suffering with life threatening disease of Lungs Cancer (PNET) and his treatment is going on AIIMS Hospital. Akash's father is currently working as labour and he is not able to fulfill his family's need. They are in very miserable situation currently, kindly help child for his chemotherapy and surgery treatment in which financial assistance required is 80,000-90,000/-.

DECLARATION:

I HEREBY DECLARE THAT THE INFORMATION GIVEN ABOVE IS TRUE AND TO THE BEST OF MY KNOWLEDGE.I AM NOT IN THE FINANCIAL POSTION TO ARRANGE FUNDS REQUIRED FOR THE TREATMENT OF MY CHILD.I AM FULLY AWARE OF THE FACT THE ORGANISATION WILL BE RAISING FUND FOR THE TREATMENT OF MY CHILD AND I HAVE NO OBJECTION WITH IT.

(SIGN OF THE FATHER/GUARDIAN)

सेवा में श्री मान महोदय

सो द वे औरगनरि लेशन

महोदय

अविनय निवेदन यह है कि मेरा नाम हांगुर प्रसाद है

और मेरे बेटे का नाम आकाश है। इसकी उम्र 1 साल

मेरे बेटे को लिंगस कैंसर है। जिसका इलाज कि
दिल्ली के शम्स में चल रहा है। डाक्टर ने मेरे बच्चे

के इलाज के लिए 80.000/90.000 हजार का खर्चा

किया है। जिसे जोड़न में मैं असमर्थ हूँ मेरे बेटे के तबियत

बहुत जादा खराब है इसलिये आपसे निवेदन है कि मेरे बेटे
के इलाज में दयाशी मदद करे में अभारी रहूंगा।

धन्यवाद

हांगुर प्रसाद

ग्राम शीतार

उत्तर प्रदेश

**K.L. HOSPITAL**

Nehuru Nagar ward no.-1 Nagar Pa.Pa.,Maharajganj, Distt-Maharajganj

Birth CertificateName of the patient Mrs. Sheela DeviW/o of Mr. Chhangur PasadR/o RautarDelivered a male baby (Akash) Baby on 19/04/2023at 4:33 min PM in this hospital by /Wt. of the child 2.5 kg Length / Blood Group /

Dr. _____

प्रबन्धक
K.L. HOSPITAL
नेहरु नगर, महाराजगंज
मोबा. 98390 11111

4
Signature



RADIOLOGY UNIT

Dr. B. R. Ambedkar Institute Rotary Cancer Hospital
All India Institute of Medical Science, New Delhi -110029

Patient Name	AKASH AKASH	Gender/Age	M/1 y
UHID	107028617	Exam Date	04/06/2024 11:14AM
OPD / Ward:	Medical Oncology	Modality	CT
Procedure Name	IRCH Chest		

Procedure: CECT of Chest

Clinical background: PNET

Mediastinum: Normal, No lymph node enlargement. Few tiny foci of calcifications are seen in bilateral hilar and left paratracheal region.

Trachea/ main bronchi: normal.

Both lungs: Air trapping, hyperinflation with multiple centrilobular nodules seen in bilateral lower lobes

Serosal spaces: Mild pleural effusion is seen along RUL (max separation of ~ 7 mm) tracking into right major fissure.

No pericardial effusion.

Additional information: Note made of rebound thymic hyperplasia

Comparison: As compared to previous scan dated 02-02-2023 , Increase in centrilobular nodules and hyperinflation seen

Impression:

Bilateral lower lobes show hyperinflation with multiple centrilobular nodules and minimal right pleural effusion ? Infective bronchiolitis

Preliminary by: Dr. Mohammed Chettiathodi (Junior Resident), 04-Jun-2024 16:07

Report Status: Verified / Dr. Krithika Rangarajan

Dr. Krithika Rangarajan

Radiologist

*****End Of Report*****



डॉ. बी. आ.
Dr. B.R. A.
अ.भा.

DR. B.R.A. IRCII, AIIMS, NEW DELHI

स्पताल
Hospital

OPR-6

IRCII No. 304803

Reg. Date-29/05/2024

Clinic Paed. Lymphoma Leukemia Clinic

Clinic No. 2024/22130

अस्पताल के अन्तर्गत
Deptt. MEDICAL ONCOLOGY
General



SES

नाम

UHID-107028617

एकक/Unit

Name AKASHI

विभाग/Dept.

S/O- CHAGUR PRASAD

Sex/Age M/1Y

नाम/Name

Phone No. 9005655901

Room 13 (Shift Afternoon)

तिथि/Date of Birth

Address RAUTAR MAHARAJ GANJ NICHDAW, UTTAR PRADESH,
Pin:273304, INDIA

AKASHI

निदान/Diagnosis

PNET

दिनांक/Date

उपचार/Treatment

22/05/24

WR # 42

Lij UCR 0.5mg IVP — d₁

Lij Actinomycin - D 0.3mg IVP — d₁

Lij Endoxan 150mg IVP < d₁
d₂

Lij Mesna 250mg IVP < d₁
d₂

Lij Zofen 2mg IV d₁ & d₂

Lij Decalon 2mg IV (सिंकर) खाली कर

Syp Zofen 150 50 50 (सिंकर) खाली कर X 3 day (3 दिन तक)

Tab Decamez 1mg BD (कमर-15) from DS

Lij GCSF 500mcg slc OD x 6 days from DS

flu T CBC + PT + KFT on 12/9/24

From 17/9

Amrekar

D2 25/5/24
D3 29/5/24
D4 31/5/24
D6 1/6/24

अंगदान-जीवन का बहुमूल्य उपहार / ORGAN DONATION - A GIFT OF LIFE

O.R.B.O. AIIMS, 26588360, 26593444, www.orbo.org Helpline-1060 (24 hrs. service)

बाहर से आने वाले रोगियों के लिए धर्मशाला की सुविधा उपलब्ध है/ Dharamshala facility is available for outstation patients



अखिल भारतीय आयुर्विज्ञान संस्थान, नई दिल्ली
ALL INDIA INSTITUTE OF MEDICAL SCIENCES, NEW DELHI
NATIONAL CANCER INSTITUTE

PHID:	107028617	Sex :	Male
General Name :	Mr. AKASH AKASH	Sample Received Date :	10/09/2024 05:55 PM
Age :	1 year 4 months 21 days	Department :	Medical Oncology
Unit Name :	Unit-I	Unit Incharge :	
Lab Name:	NCI CORE LAB	Lab Sub Centre:	
Reg. Date :	22/09/2023 11:05 AM	Sample Collection Date:	10/09/2024 01:53 PM
Report Generated Date:	10/09/2024 07:02 pm	Dept / IRCH No:	304803
Recommended By:	Dr. Amlesh Seth	Lab Reference No:	2592

Sample Details : E100924590 (Blood)

Report

Test Name (Methodology)	Result	UOM	Comment	Biological Reference
<u>CBC</u>				
Hemoglobin (Cyanide Free Colorimetric)	11.400	g/dL		• 13 - 17 g/dL
Hematocrit (Calculated)	36.8115	%		• 40 - 50 %
RBC Count	4.850	10 ⁶ /μL		4,500 - 5,500
WBC Count (Peroxidase Activity)	10.060	10 ⁶ /μL		• 4 - 10 10 ³ μL
Platelet Count	309	10 ³ /μL		150,000 - 400,000
RDW	75.900	fL		• 83 - 101 fL
MCH (Calculated)	23.5052	pg		• 27 - 32 pg
MCHC (Calculated)	30.9686	g/dL		• 31.5 - 34.5 g/dL
RDW (Calculated)	19.200	%		• 11.6 - 15 %
<u>DLC</u>				
Neutrophils (Peroxidase Activity)	60.200	%		40,000 - 80,000
Lymphocytes	20.400	%		20,000 - 40,000
Eosinophils	4.400	%		0,000 - 7,000
Monocytes	8.600	%		3,000 - 11,000
Basophils	0.800	%		0,000 - 2,000
Neutrophils - Abs	6.05612	10 ³ /μL		2,000 - 7,000
Lymphocytes - Abs	2.05224	10 ³ /μL		1,000 - 3,000
Eosinophils - Abs	0.44264	10 ³ /μL		0.020 - 0.500
Monocytes - Abs	0.86516	10 ³ /μL		0.200 - 1,000
Basophils - Abs	0.08048	10 ³ /μL		0.000 - 0.100

Overall Comment :



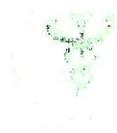

अखिल भारतीय आयुर्विज्ञान संस्थान, नई दिल्ली
ALL INDIA INSTITUTE OF MEDICAL SCIENCES, NEW DELHI
NATIONAL CANCER INSTITUTE

IPID:	107028617	Sex :	Male
Patient Name :	Mr. AKASH AKASH	Sample Received Date :	10.09.2024 05:47 PM
Age :	1 year 4 months 21 days	Department :	Medical Oncology
Unit Name :	Unit-I	Unit Incharge :	
Lab Name:	NCL CORE LAB	Lab Sub Centre:	
Reg Date:	22.09.2023 11:05 AM	Sample Collection Date:	10.09.2024 01:53 PM
Report Generated Date:	10.09.2024 08:32 pm	Dept / IRCH No:	304803
Recommended By:	Dr. Amlesh Seth	Lab Reference No:	2184

Sample Details : S100924591 (Blood)

Report

Test Name (Methodology)	Result	UOM	Comment	Biological Reference
-------------------------	--------	-----	---------	----------------------

LFT

Albumin (BCG Dye Binding)	4.700	g/dL		• 3.2 - 4.8 g/dL
TOTAL BILIRUBIN (Vanadate Oxidation)	0.400	mg/dL		• 0.3 - 1.2 mg/dL
DIRECT BILIRUBIN (Vanadate Oxidation)	0.100	mg/dL		• < 0.3 mg/dL
INDIRECT BILIRUBIN (Calculated)	0.3	mg/dL		• < 0.9 mg/dL
SGPT (ALT) (IFCC)	47	U/L		• 10 - 49 U/L
SGOT (AST) (Modified IFCC)	68	U/L		• < 34 U/L
TOTAL PROTEIN (Biuret)	7.100	g/dL		• 5.7 - 8.2 g/dL
ALP (ALP) PHOSPHALASE (Colorimetric Calculated)	251	I.U.		• 46 - 116 U/L
ALP (ALP) (Colorimetric Calculated)	2.4			• 2.5 - 3.4 g/dL
AG Ratio (Calculated)	1.95833	ratio		• 1.2 - 2.2 ratio
Gamma-Glutamyl Transferase	9			• < 73 U/L

RFT

UREA (Nitrogenase with GLDH)	27.800	mg/dL		• < 50 mg/dL
CREATININE (Jaffe)	0.250	mg/dL		• 0.7 - 1.3 mg/dL
CALCIUM	10.300	mg/dL		• 8.7 - 10.4 mg/dL
PHOSPHOROUS (Phosphomolybdate UV)	6.000	mg/dL		• 2.4 - 5.1 mg/dL
SODIUM (Na+) (ISE)	140	mmol/L		• 132 - 146 mmol/L
POTASSIUM (K+) (ISE)	4.100	mmol/L		• 3.5 - 5.5 mmol/L
CHLORIDE (Cl-) (ISE)	109	mmol/L		• 99 - 109 mmol/L
Uric Acid (Uricase Peroxidase)	3.200	mg/dL		• 3.7 - 9.2 mg/dL

Overall Comment :



डॉ. बी. आर. अम्बेडकर संस्थान गेजेटेड
Dr. B.R. Ambedkar

र अस्पताल
Hospital
OPR-6
REMISES

DR. B.R.A. IRCH, AIIMS, NEW DELHI

Reg. Date-29/05/2024

Clinic No. 2024/22130



UHID-107028617

अस्पताल IRCH No. 304803

एकक / Unit
विभाग / Dept.

Deptt. MEDICAL ONCOLOGY
General

नाम / Name

Aakash

नाम

Name AKASH

S/O- CHAGUR PRASAD

Phone No. 9005655901

Address RAUTAR MAHARAJ GANJ NICHDAW, UTTAR
PRADESH, Pin:273304, INDIA

Sex/Age M/1Y

Room 13 (Shift Afternoon)

जन्म तिथि / Date of Birth

No. _____

निदान / Diagnosis

PNET-

दिनांक / Date

उपचार / Treatment

No so far local site

Ref to AT - for
local site AT

Source on baby

26/6/24, kindly refer (Dr. A. Bhowmik on 11/6/24)

Bring all necessary reports.

Correspondence (2) Med. Onc

(Signature)

अंगदान-जीवन का बहुमूल्य उपहार / ORGAN DONATION - A GIFT OF LIFE

●R.B.●AIIMS, 26588360, 26593444, www.orbo.org Helpline-1060 (24 hrs. service)

बाहर से आने वाले रोगियों के लिए धर्मशाला की सुविधा उपलब्ध है / Dharamshala facility is available for outstation patients



डॉ. बी. आर.
Dr. B.R. Am
अ.भा.अ

संस्कारमार्ग से लंबे धर्मलायनम

बहि,
अस्पताल के अन्दर

एकक / Unit _____
विभाग / Dept. _____

नाम / Name
Akash

निदान / Diagnosis
PNEU

दिनांक / Date

1/6/24
①
②
③
④
⑤
⑥
⑦
⑧
कामका-15

नाम
Name AKASH
S/O- CHAGUR PRASAD
Phone No. 9005655901
Address RAUTAR MAHARAJ GANJ NICHDAW, UTTAR
PRADESH Pin:273304, INDIA

304803

DR. B.R.A. IRCILAHIMS, NEW DELHI

Peds = 4/4/24
जेटरी कैंसर अस्पताल
UHID-107028617

206
OPR-6



AKASH_AKASH

उपचार / Treatment

WR # 33

1) 250ml NS d₁-d₃ - 750ml
2) mesna 200mg IVP HR 0, 3 & 6 [d₁-d₃]
3) UP-16 40mg in 250ml 5% dextrose (d₁-d₃)
4) Zofen 2mg IV] d₁-d₃
5) Decore 2mg IV
6) Syb. Zofen 1tsp. BID (d₁-d₅) (तापक) } 250ml
7) Tab. Decore x 1mg 0-0 (d₁-d₅) (तापक)
8) GCSF 50mg SLC OD x 6 days from D₅.
flu + CBC + LFT + KFT on. 20/06/2024

Summer baby

20 JUN 2024

Missed

6/6/24

2/6/24

6/6/24

2/6/24

6/6/24

OK D/C



बहुमूल्य उपहार / ORGAN DONATION - A GIFT OF LIFE
8360, 26593444, www.orbo.org Helpline-1060 (24 hrs. service)

धर्मशाला की सुविधा उपलब्ध है / Dharamshala facility is available for outstation patients

AKASH_AKASH



डॉ. बी. आर.
Dr. B.R. Am
अ.भा.अ

संस्कृत विश्वविद्यालय

बहि,
अस्पताल के अन्दर

एकक / Unit
विभाग / Dept.

नाम / Name

Akash

नाम
Name AKASH
S/O- CHAGUR PRASAD
Phone No. 9005655901
Address RAUTAR MAHARAJ GANJ NICHDAW, UTTAR
PRADESH Pin:273304, INDIA

Peds = 4/4/24
गोदरी कैंसर अस्पताल
UHID-107028617

206
OPR-6

304803



DR. B.R.A. IRCH, AIIMS, NEW DELHI

AKASH_AKASH

निदान / Diagnosis

PNEU

दिनांक / Date

उपचार / Treatment

WR # 33

- 1
- 2
- 3
- 4
- 5
- 6
- 7
- 8

1) 200mg IV
2) 200mg IV
3) 40mg in 250ml 5% dextrose (d1-d3)
4) 2mg IV
5) 2mg IV
6) Syb. Zofen 1 tsp. BID (d1-d5) (फोफेक)
7) Tab. Decamx + IM (d1-d5) फोफेक
8) 50mg SLIC OD x 6 days from D5.
flu + CBC + UFT + KFT on 12/06/2024

Summer baby

20 JUN 2024

Missed

6/6/24

6/6/24

7/6/24

6/6/24

7/6/24

6/6/24

OK D/C



02108241632 107028617



AKASH_AKASH

बहुमूल्य उपहार / ORGAN DONATION - A GIFT OF LIFE
8360, 26593444, www.orbo.org Helpline-1060 (24 hrs. service)

मशाला की सुविधा उपलब्ध है / Dharamshala facility is available for outstation patients

oncology issue

file *W*



Date: ~~1/18/24~~
Time: 7:30 AM

~~2/18/24~~

~~3/18/24~~

kindly make

duplicate *W*



29/7/24

30/7/24

31/7/24

OK to

to

25/7/24

WR#39

(Daycar)

Rpt. above cycle

8-C SF

(distal-18)

Fv with

CR C

7 LF T/R

on 22/8

23/8/24

D1-GUR
02/8/24

Vannabaly

D2
3/8/24

D3
4/8/24

D4
5/8/24

D5
6/8/24

अखिल भारतीय आयुर्विज्ञान संस्थान, नई दिल्ली
All India Institute Of Medical Sciences, New Delhi

R-6

107028617

Mr. AKASH AKASH

1Y 4m

Dept of Laboratory Medicine

21-Aug-2024 18:50 PM

Sex :

Male

Sample Received Date :

21-Aug-2024 18:50 PM

Department :

Medical Oncology

Lab Sub Centre:

Smart Lab New OPD Block

Sample Collection Date:

21-Aug-2024 14:18 PM

Lab Reference No:

2414488760

07028617

7028617

By:

S: LH2108241099

Sample Type : Whole Blood

Report

OGY

Result	UOM	Reference
10.90	g/dL	11.0 - 14.0
35.70	%	30 - 38
4.64	10 ⁶ µL	3.9 - 5.1
12.25	10 ³ µL	6.0 - 16.0
445.00	10 ³ µL	200 - 550
76.90	fL	72 - 84
23.50	pg	25 - 29
30.50	g/dL	32 - 36
19.00	%	11.6 - 14
69.10	%	30-60%
19.70	%	29-65%
2.40	%	1-4%
8.60	%	2-10%
0.20	%	0-1%
0	%	
8.46	10 ³ µL	1.0-7.0
2.41	10 ³ µL	3.5-11
0.30	10 ³ µL	0.1 - 1.0
1.05	10 ³ µL	0.2 - 1.0
0.03	10 ³ µL	0.02 - 0.1

-----End of Report-----

Dr. Tushar Sehgal
(Hematology & Coagulation)

Dr. Sunceta Meena
(Serology)

Dr. Devendra Kr. Verma (M.D.)
Laboratory Medicine)
21-Aug-2024 19:24

- 750

- d3 }

d1 - d3 }

25%

D5:

124

1

10

C1

its



अखिल भारतीय आयुर्विज्ञान संस्थान, नई दिल्ली
All India Institute Of Medical Sciences, New Delhi

UHID: 107028617 Sex: Male
Patient Name: Mr. AKASH AKASH Sample Received Date: 21-Aug-2024 19:29 PM
Age: 1Y 4m Department: Medical Oncology
Lab Name: Dept of Laboratory Medicine Lab Sub Centre: Smart Lab New OPD Block
Reg Date: 21-Aug-2024 18:54 PM Sample Collection Date: 21-Aug-2024 14:18 PM
Recommened By: Lab Reference No: 2414458792
Sample Details: LC2108241632 Sample Type: Serum

Report

BIOCHEMISTRY

Test Name	Result	UOM	Reference
Urea	28	mg/dL	17 - 49
Creatinine	0.2	mg/dL	0.2 - 0.4
Uric Acid	2.6	mg/dL	3.4 - 7.0
Calcium	9.8	mg/dL	9-11
Phosphat	5.8	mg/dL	2.5-4.5
Sodium	143	mmol/L	135 - 145
Potassium	4.1	mmol/L	3.5-5.1
Chloride	106	mmol/L	98-107
Bilirubin (T)	0.26	mg/dL	0 - 1
Bilirubin (D)	0.14	mg/dL	0 - 0.2
Bilirubin (I)	0.12	mg/dL	0 - 0.9
ALT	26	U/L	0 - 26
AST	38	U/L	~40
ALP	246	U/L	142 - 335
Total protein	7.1	g/dL	5.6 - 7.5
Albumin	4.6	g/dL	3.8 - 5.4
Globulin	2.5	g/dL	3.0 - 3.7
A/G ratio	1.8		0.8-2.0

-----End of Report-----

Dr. Sanjiv Kumar Datta
(Biochemistry & Immunoassay)

Dr. Tushar Sehgal
(Hematology & Coagulation)

Dr. Suneeta Meena
(Serology)

Dr Ranjan Yadav MD (Lab
Medicine)
22-Aug-2024 07:48



RADIOLOGY UNIT

Dr. B. R. Ambedkar Institute Rotary Cancer Hospital
All India Institute of Medical Science, New Delhi -110029

Patient Name	AKASH AKASH	Gender/Age	M/1 y
UHID	107028617	Exam Date	04/06/2024 11:14AM
OPD / Ward:	Medical Oncology	Modality	CT
Procedure Name	IRCH Chest		

Procedure: CECT of Chest

Clinical background: PNET

Mediastinum: Normal, No lymph node enlargement. Few tiny foci of calcifications are seen in bilateral hilar and left paratracheal region.

Trachea/ main bronchi: normal.

Both lungs: Air trapping, hyperinflation with multiple centrilobular nodules seen in bilateral lower lobes

Serosal spaces: Mild pleural effusion is seen along RUL (max separation of ~ 7 mm) tracking into right major fissure.

No pericardial effusion.

Additional information: Note made of rebound thymic hyperplasia

Comparison: As compared to previous scan dated 02-02-2023 , Increase in centrilobular nodules and hyperinflation seen

Impression:

Bilateral lower lobes show hyperinflation with multiple centrilobular nodules and minimal right pleural effusion ? Infective bronchiolitis

Preliminary by: Dr. Mohammed Chettiathodi (Junior Resident), 04-Jun-2024 16:07

Report Status: Verified / Dr. Krithika Rangarajan

Dr. Krithika Rangarajan

Radiologist

*****End Of Report*****



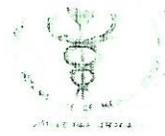

¹⁸F-FDG WHOLE BODY PET-CT STUDY

Patient Name: AKASH		Age/Sex: 9 m Y/M
Study ID: FDGN/34333/24	UHID: 107028617	Date: 20.03.2024

Indication: Ewing's sarcoma right chest wall, post 8 cycles of chemo (last on 14.02.2024).

Procedure: PET-CT acquisition was done 60 minutes after injection of 10 mCi ¹⁸F-FDG by intravenous route, from the level of orbits to toe. CT was done for attenuation correction and anatomical localization.

PET-CT Findings:

Head and Neck: Increased FDG uptake noted in adenoids – physiological. Few non FDG avid asymmetric bilateral level cervical lymph nodes noted – benign.

Thorax: FDG avid patchy consolidation/ ground glass opacities noted in the right lung middle lobe and both lung lower lobe. Physiological FDG uptake is seen in the myocardium.

Abdomen-Pelvis: Borderline hepatomegaly (span 8.4 cm CC) with no focal lesion on CT. Normal FDG distribution is noted in the liver, spleen, kidneys, gastrointestinal tract and urinary bladder.

Musculo-Skeletal System: Degenerative changes noted in the spine.

IMPRESSION:

- No definite evidence of metabolically active residual disease in the present study.
- Metabolically active avid patchy consolidation/ ground glass opacities noted in the right lung middle lobe and both lung lower lobe – likely infective.
- No previous scan available for comparison.