



SAW THE WAY FOUNDATION.

PATIENT REGISTRATIN FORM FOR MEDICAL ASSISTANCE.

DATE:29-AUG-2024.

PATIENT DETAILS:

PATIENT'S NAME :ARPIT YADAV

AGE: 04 yrs

GENDER : MALE

FATHER'S NAME: Mr. AJAY KUMAR YADAV

OCCUPATION: UNEMPLOYED

MOTHER'S NAME : Mrs. SADHNA YADAV

OCCUPATION : Home maker

SIBLING :1 BROTHER

FAMILY INCOME: NA

PATIENT SUFFERING FROM :EYE CANCER (RETINOBLASTOMA)

TREATMENTIS DONE AT :Aiims Hospital, New Delhi



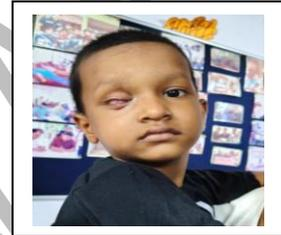

PATIENT SUMMARY:

Arpit Yadav is suffering with life threatening disease of Eye Cancer (Retinoblastoma) and his treatment is going on AIIMS Hospital. Arpit's father is currently unemployed and he is not able to fulfill his family's need. They are in very miserable situation currently, kindly help child for his chemotherapy and surgery treatment in which financial assistance required is 1,50,000/-.

DECLARATION:

I HEREBY DECLARE THAT THE INFORMATION GIVEN ABOVE IS TRUE AND TO THE BEST OF MY KNOWLEDGE.I AM NOT IN THE FINANCIAL POSTION TO ARRANGE FUNDS REQUIRED FOR THE TREATMENT OF MY CHILD.I AM FULLY AWARE OF THE FACT THE ORGANISATION WILL BE RAISING FUND FOR THE TREATMENT OF MY CHILD AND I HAVE NO OBJECTION WITH IT.

(SIGN OF THE FATHER/GUARDIAN)

श्रीमान
श्री दा वे औरमनाडिजेवन
महोदय

अविन्य निवदन यह है की नाम साधन यादव है।

मेरे लोटे का नाम अर्पित यादव है। इसकी उम्र ० चार
जाल है। मेरे लोटे को आरपी का केसर है। जिसका
डालाज दिल्ली के एम्स दृष्टि में चल रहा है।

डाक्टर ने लोटे के इलाज के लिए 1-5000000000
का खर्ची बताया है। जिस जोड़ने में असमर्थ हूँ।
मेरे लोटे की ताकियत बहुत खराब है। इसी लिए संस्था से
मदद ले रही हूँ।

आपसे निवेदन है मेरे लोटे का इलाज करने में लिये
आर्थिक सहायता प्रदान किये में आषकी बहुत
आभारी रही हूँ।

धन्यवाद

साधना यादव

अनसूता अरवड़ी

पुथागराज

उत्तर प्रदेश



MIS 2021-0120

Patient Name: MASTER ARPIT YADAV	Center Name: A S HEALTH SQUARE
Age / Sex: 4 Y / M	Referred By: AIIMS
Patient ID: 34005	Date: 12/06/2024

CEMRI BRAIN WITH ORBIT

MR IMAGING OF BILATERAL ORBITAL REGION WAS PERFORMED ON A 1.5 T MR SYSTEM USING STIR, T1W AND T2W SECTIONS IN AXIAL AND CORONAL PLANES AND CORRELATED WITH T2W SAGITTAL OBLIQUE IMAGES. ADDITIONAL, AXIAL T2 & FLAIR IMAGES OF BRAIN WERE OBTAINED. THE POST CONTRAST STUDY WAS PERFORMED AFTER I.V. INJECTION OF GADOLINIUM.

Clinical profile: Follow up case of retinoblastoma.

ORBIT:

There is disorganization of right eyeball with altered signal intensity seen in posterior segment with area of vitreous hemorrhage with retinal detachment.

Right lacrimal gland is bulky with increased enhancement.

No residual enhancing mass is seen.

Left globe appears normal in MR morphology. No obvious vitreous hemorrhage and retinal detachment is seen. Bilateral optic nerves show normal signal intensity and contours.

Extra-ocular muscles, intraconal and extraconal spaces show normal MR morphology with no evidence of any obvious focal signal alteration or collection apparent at present on the available MR images.

Retro-ocular space and fat planes are preserved. Optic chiasma appears normal in contours and signal intensity.

BRAIN:

Cerebral parenchyma show normal MR morphology with maintained grey-white matter differentiation. No focal lesion is seen. No midline shift seen. Corpus callosum is normal. No evidence of restricted diffusion noted.

The basal ganglia, thalami and internal capsules appear normal.

The mid-brain, pons and medulla appear normal. The cerebellum appears normal.

The ventricular system appears normal. The sulci, fissures & basal cisterns appear normal.

The pituitary gland and bilateral parasellar regions appear normal.

IMPRESSION: MR findings reveal

- Disorganization of right eyeball with altered signal intensity in posterior segment with area of vitreous hemorrhage with retinal detachment.

Please correlate clinically.

Dr. SANDEEP DUA

HOD Radiology
MBBS, MD

The above report is a professional opinion and needs to be correlated with clinical history and other relevant investigation for final diagnosis. If in case results are alarming or unexpected may be due to typographic errors, hence please contact within 7 days. (K)

(A Unit of Superb Imaging)

H-1A, Main Market Road, Hauz Khas, New Delhi-110016

Website : myhealthsquare.com + E-mail : info@myhealthsquare.com

14B PHDU

डा० राजेन्द्र प्रसाद नेत्र विज्ञान केन्द्र
Rajendra Prasad Centre for Ophthalmic Sciences

एम.आर.-9
M.R.-9

UK RAJENDRA PRASAD CENTRE FOR OPHTHALMIC SCIENCES
 UHID:107391409 Date: 19/07/2024 11:56:21 AM
 CR No.:R 030049 24 Ward Name: 1B Bed No: 138
 Name: MR ARPIT YADAV Unit In-charge: Dr. M S Bajaj Unit-V
 Age: 4 Y 11 M 11 D ACCOUNTS-21-25311 202425 RS 140
 Address: ALLAHABAD, UTTAR PRADESH

नई दिल्ली- 110029
ncs, New Delhi-110029
ATION RECORD

नाम
Nan
सेवा
Ser

वैवाहिक स्थिति Marital Status	के.पं.सं. C.R. No.
व्यवसाय Occupation	धर्म Religion स्थिति Status

Referred by Dr. SR DPHDU Requesting Doctor to Dr. SR PHDU Consultant & Specially

Findings : Date : 20/7/24

Respected man,
clo (R) Extraorbital RB T scope of HD/CT Probed
to know for (R) nucleus & GA knowledge evaluate of sin disease
for surgery. T two firmell over nasal &
lateral canthi area.

Diagnosis or Impression :
Diplopia
D. Mittal
Dr.

20/7/2024
Thanks for Referral
c/s/By Peds HDU SR

Recommendations: clo (R) Extraorbital RB now 0 clo pustules @ bridge of
nose & lateral canthus of eye.

O/E
vitals stable
S/S Exam. well
-> Mupirocin ointment LABD
- Syp. AMOXICLAV (228mg/5ml) 5ml TDS x 5
- local hygiene explained
- R/V after 5 days
Consultant's Signature
Aditya

अखिल भारतीय आयुर्विज्ञान संस्थान, नई दिल्ली

UNIT: 107391409
Age: 4 years 5 months 12 days
Sex: Male
Unit: Unit-I
Department: Medical Oncology
Lab No.: NCI CORE LAB
Report generated Date: 13/06/2024 07:39 pm
Report generated By: Mr nitin

Name: Mr Arpit Yadav
Sex : Male
Verification Time: 13/06/2024 07:39 pm
Lab Ref No: 1744
Unit Incharge :
Sample Collection Date: 13/06/2024 10:07 am
Lab Sub Centre:
Dept / IRCH No: 316601
Sample Recieved Date: 13/06/2024 04:47 PM

Case Details : E130624209

Report

Parameter	Result	Comment	Normal Range
Haemoglobin	8.300 g/dL		• 13 - 17 g/dL 0Y - 100Y (M)
Hematocrit	32.825 %		• 40 - 50 % 0Y - 100Y (M)
RBC Count	3.750 $10^{15}/\mu\text{L}$		• 4.5 - 5.5 $10^{15}/\mu\text{L}$ 0Y - 100Y (M)
WBC Count	2.790 $10^9/\mu\text{L}$		• 4 - 10 $10^9/\mu\text{L}$ 0Y - 100Y (A)
Platelet Count	197 $10^9/\mu\text{L}$		• 150 - 400 $10^9/\mu\text{L}$ 0Y - 100Y (A)
RDW	87.000 fL		• 83 - 101 fL 0Y - 100Y (A)
MCV	24.5 pg		• 27 - 32 pg 0Y - 100Y (A)
MPV	18.9057 g/dl		• 31.5 - 34.5 g/dl 0Y - 100Y (A)
PLT	23.160 %		• 11.6 - 15 % 0Y - 100Y (A)
Neutrophils	5.100 %		• 40 - 80 % 0Y - 100Y (A)
Lymphocytes	02.900 %		• 20 - 40 % 0Y - 100Y (A)
Monocytes	1.800 %		• 0 - 7 % 0Y - 100Y (A)
Eosinophils	12.850 %		• 3 - 11 % 0Y - 100Y (A)
Basophils	0.900 %		• 0 - 2 % 0Y - 100Y (A)
Neutrophils Abs	11.3574 $10^9/\mu\text{L}$		• 2 - 7 $10^9/\mu\text{L}$ 0Y - 100Y (A)
Lymphocytes Abs	2.38391 $10^9/\mu\text{L}$		• 1 - 3 $10^9/\mu\text{L}$ 0Y - 100Y (A)
Monocytes Abs	0.06822 $10^9/\mu\text{L}$		• 0.02 - 0.5 $10^9/\mu\text{L}$ 0Y - 100Y (A)
Eosinophils Abs	0.46996 $10^9/\mu\text{L}$		• 0.2 - 1 $10^9/\mu\text{L}$ 0Y - 100Y (A)
Basophils Abs	0.02411 $10^9/\mu\text{L}$		• 0 - 0.1 $10^9/\mu\text{L}$ 0Y - 100Y (A)

Overall Comment :

Authorized Signatory

Verified By
(anjulabnci)

(L) USG AL - 24mm.

24/8/24

enhancement seen overlying the eyeball likely due to sunel.

HPE

⇒ poorly diff. RB is extensive necrosis & calcification.

⇒ optic N. & its sheath margin free of tumor.

Ant conj mass ⇒ fibromuscular tissue.

Deeper section ⇒ Awaited.

Adv

→ continue chemotherapy

→ (RE) [8/10 ~~EMC~~ Mitox 4T/1D x 3 wks
8/10 ocupel. BD

⇒ Date for EUA after 2 months.

Shamshad
Jr

26/4/24
27/10/2024
R.No. 63
8:30 AM

14/03/24

kindly allow accommodation in Pharamsheli.

Dr. R.P. Centre for Ophthalmic Sciences
Dr. R.P. Centre for Ophthalmic Sciences
Dr. R.P. Centre for Ophthalmic Sciences



डॉ. बी. आर. अम्बेडकर संस्थान रोटरी कैंसर अस्पताल
Dr. B.R. Ambedkar Institute Rotary Cancer Hospital
 अ.भा.आ.सं अस्पताल/A.I.I.M.S. Hospital
 बहिरंग रोगी विभाग/ Out Patient Department

OPR-6

अस्पताल के अन्दर धूम्रपान मना है / SMOKING PROHIBITED IN HOSPITAL PREMISES

216601

207

एकक/Unit _____
 विभाग/Dept. _____

नाम/Name

Ankit Yadav

DR. B.R.A. IRCHA, AIIMS, NEW DELHI

UID: 10791409

IPCH No. 16601



General

ध/ Date of Birth

नाम

Name ANKIT YADAV

SR - ANIL YADAV

Phone No. 0117405029

Address ALLIABAD, UTTAR PRADESH, INDIA

Sex/Age M/4Y

निदान/Diagnosis

दिनांक/Date

5/8/24

C#6

1. Inj VCR 1mg 10P - d1
 2. Inj Carboplatin 370mg in 10P - d1
 3. Inj VP-16 in 10P - d1
- d1 - 100mg
 d2 - 100mg

DAYCARE 12/3/INCL
 MEDICAL ONCOLOGY AIIMS
 Date 15/8/24
 Time 7:30 AM

DAYCARE 12/3/INCL
 MEDICAL ONCOLOGY AIIMS
 Date 16/8/24
 Time 7:30 AM

WT = ~~14.9kg~~ 14.9kg
 Ht = 105cm

Antiemetic - Acute/ Samik

on 29/8/24
 with CBC + LFT/AF

[Signature]

अंगदान-जीवन का बहुमूल्य उपहार / ORGAN DONATION - A GIFT OF LIFE

O.R.B.O.AIIMS, 26588360, 26593444, www.orbo.org Helpline-1060 (24 hrs. service)

बाहर से आने वाले रोगियों के लिए धर्मशाला की सुविधा उपलब्ध है/ Dharamshala facility is available for outstation patients



**Dr. B. R. AMBEDKAR INSTITUTE ROTARY CANCER HOSPITAL
ALL INDIA INSTITUTE OF MEDICAL SCIENCES NEW DELHI**

Date:
14-08-2024

DISCHARGE SLIP

Indoor RegNo.:0

UHID: IRCH
No.:316601

Ward:DayCare

Consultant Name:DR. SAMEER
BAKHSHI

Patient Name:Arpit Yadav

Age:4 **Sex:**Male

Admission Date:8/14/2024 12:00:00
AM

Chemo. Protocol:

Diagnosis: OTHERS

Cycle/Day: c6

DRUGS ADMINISTERED

CHEMOTHERAPY/IMMUNOTHERAPY GIVEN

SNo.	Drug Name	Drug Other	Final Dose	Unit	Soln	Infusion
1		inj vcr	1mg	-	-	IVP
2		inj Carboplatin	370mg	500 ml	5%D	1 hr
3		inj Etoposide	100mg	500 ml	5%D	1 hr

Advice:

Re-appointment In:

On:

Prescribed Treatment


Dr. NIKHIL VASUDEVA
 Senior Resident
 Medical Oncology
 BRAIRCH, AIIMS, New Delhi